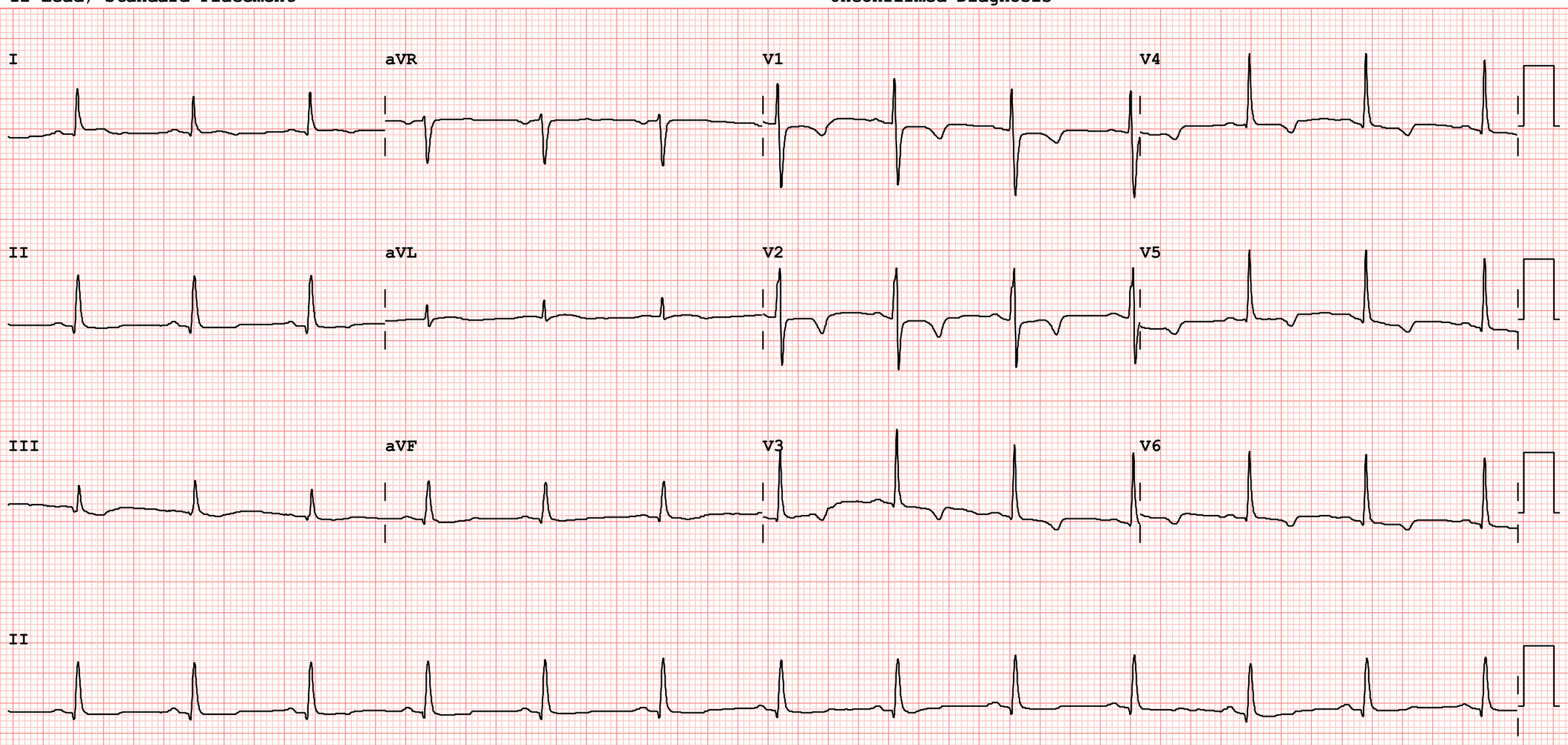
THANNI VEERAMMA 12/09/2024 10:22:52

62 Years Female SRINIVASA HEART CENTRE,HNK,WGL.

Rate	77	. SINUS RHYTHM.....normal P axis, V-rate 50- 99
RR	779	. ABNORMAL R-WAVE PROGRESSION, EARLY TRANSITION.....QRS area>0 in V2
PR	149	. ABNRM T, CONSIDER ISCHEMIA, ANTEROLATERAL LDS.....T <-0.20mV, I aVL V2-V6
QRSD	87	. BASELINE WANDER IN LEAD(S) V3,V6
QT	370	
QTcB	419	
QTcF	402	
--AXIS--		
P	39	
QRS	53	
T	-63	

- ABNORMAL ECG -

12 Lead; Standard Placement Unconfirmed Diagnosis



Device: Speed: 25 mm/sec Limb: 10 mm/mV Chest: 10.0 mm/mV F 60~ 0.15-150 Hz 100B CL P?